1998Se est. OULNO open access journal

Volume 13 • Issue 4 • 2014 • 1560-2133



WE LEFT OUT THE UNNECESSARY.

TRAVATAN[®] BAK-FREE SOLUTION.

Introducing the first and only multi-dose prostaglandin analogue with the IOP-lowering power patients need, without the BAK. Choose what's necessary for your patients.



THE BAK-FREE WAY

For more information on the product please contact your local **Alcon**^{*} representative



a Novartis company

Asian Journal of OPHTHALMOLOGY

Submit your article now to the

Asian Journal of OPHTHALMOLOGY

a peer-reviewed online open access journal.

There are **no** publication costs, hidden fees or charges.

Chief editor: Paul Chew

The objectives of Asian Journal of Ophthalmology are as follows:

- To provide a platform for the publication of information with a focus on Ophthalmology in Asia
- To disseminate information that will improve the care of patients with all types of ophthalmological disorders, with a special focus on glaucoma
- To increase the understanding of such disorders through reporting of educational activities
- To publish the results of research programmes to expand knowledge about the causes, prevention, and treatment of ophthalmological disorders
- To work closely with Asian and international researchers to achieve these aims
- To provide a forum for young and relatively inexperienced researchers to present their research results as Original Articles via an international platform
- To maintain and promote relationships with any organisation with similar goals.

For more information, an article template and submission guidelines, see **www.asjoo.com**

PUBLICATION SCHEDULE 2014-2015:

| 2014 | | 2015 | |
|----------------|------------------------|---------------|------------------------|
| September 2014 | 14-1 | February 2015 | 14-4: Special issue on |
| September 2014 | Highlights print issue | | Generic Medications |
| | (APGC) | April 2015 | 15-1 |
| October 2014 | 14-2 | July 2015 | 15-2 |
| December 2014 | 14-3 | October 2015 | 15-3 |
| | | January 2016 | 15-4 |

www.asjoo.com Se open acces journal Se est. 1998

A case series of bilateral electric cataract in high-voltage electrical injury

K. Fariduddin,¹ S. Samanta,² C. Chakraborty² ¹IIMSAR, Haldia, WB;²CNMCH, Kolkata, WB, India

Key words: Electric cataract, lagophthalmos, chorioretinal lesion, subcapsular vacuoles, high-voltage electric current

Introduction

A 39 year-old female presented with progressive diminution of vision in the right eye for six months after sustaining an injury from a high-voltage electric current to the right side of her forehead, face, around the right eye and to the scalp. On examination with the slit lamp, the right eye showed a mature cataract and anterior subcapsular opacities, with early lental opacity in left eye. She suffered from lagophthalmos and slight conjunctival congestion in the right eye. Vision in the right eye was only perception of light and in the left eye accurate projection of rays and 6/24. From the history, the type of injury (wound of entry and exit), and slit-lamp examination confirmed a case of bilateral electric cataract. We performed manual smallincision cataract surgery with posterior chamber intraocular lens implantation in right eye and in the left eye, using local anesthesia. Postoperative visual acuity was only 3/20 in the right eye and 6/6 in the left eye. In this case we have seen three circumscribed retinal lesions in the right eye; the left eye it was normal. This has been documented.

The second case was a 20-year-old male, who was admitted to our center with bilateral electric cataract. He was treated the same way as the first case. He regained normal BCVA after cataract surgery with posterior chamber intraocular lens implantation.

Case report

Case 1 is a 39-year-old female who presented to our outpatient department with painless, progressive dimness of vision in her right eye that started six months previously, and inability to close the right eye properly. She had suffered from a high-voltage electric injury about six months before, while she was doing her morning work in her own home. She had been unconscious for about 15 minutes and was admitted to a nearby private hospital in Tamluk, West Bengal, where she was given primary treatment.

Correspondence: Dr. Khandkar Fariduddin, Assistant Professor, Department of Ophthalmology, Malda Medical College and Hospital, Malda, WB, India. E-mail: K33fariduddin@gmail.com

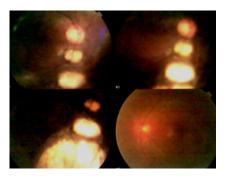

Fig. 1. Lagophthalmos (first case).

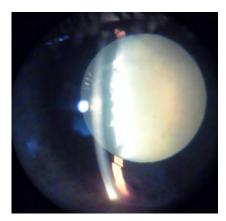

Fig. 2. Anterior subcapsular opacities.

On examination at our center there was lagophthalmos (Fig. 1) in the right eye due to severe scar tissue formation in the upper and lower lid. There was scar tissue on the forehead and the right side of her face and areas of alopecia and scarring on her scalp. Slit lamp examination showed a milky white lens (Fig. 2) with anterior subcapsular opacities. Conjunctiva was slightly congested in the right eye. Cornea, sclera, iris and anterior chamber were normal in both eyes. Ocular movement was full in both eyes. Visual acuity was only perception of light with accurate projection of rays in the right eye and 20/20 in the left eye. Upon examination with a direct ophthalmoscope, the dilated fundus of the left eye was within the normal limit and the dilated fundus of the right eye was obscured by lens opacity. Intraocular pressure was 14.0 mmHg in both eyes, measured by applanation tonometry.

After admission of the patient, we did all routine examinations. We then performed a correction of the lagophthalmos (Fig. 3) with the assistance from a plastic surgeon. After two weeks, we performed smallincision cataract surgery and posterior chamber intraocular lens implantation in the right eye under peribulbar anesthesia.

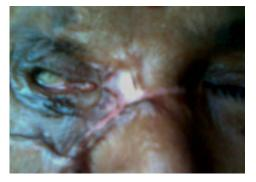

Fig. 3. Lagophthalmos after plastic reconstruction.

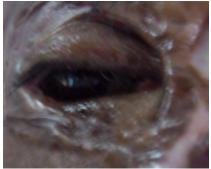

Fig. 4. Three circumscribed lesions in the retina of the right eye (first case).

Surgery was successful and the patient's vision improved only to 3/20 from PL postoperatively after two weeks. Before the electric injury, there was no evidence of diminished vision in both eyes. Thorough fundus examination by direct and indirect ophthalmoscope (+20D and +90D) revealed presence of three circumscribed chorioretinal lesions (Fig. 4) in the retina, starting from just below the fovea. We did fundus photography for documentation. The patient was referred to a retinologist for further evaluation and management of the case. After two months, the patient developed cataract in the left eye which was operated by the same method and vision was 20/20 postoperatively with normal fundus findings.

Case 2 was a 20-year-old male patient who presented to our hospital with progressive dimness of vision in both eyes, but worse in the right eye than in the left eye. The patients had suffered electric injury on the right side of the scalp four months previously. Upon examination, vision was F.C 2 ft in the right eye and 6/18 in the left eye. Slit lamp examination revealed anterior subcapsular vacuoles in both eyes. Fundus detail in right eye was not well seen and in left eye it was within normal limits. Other ocular findings are within normal limits. There was area of alopecia on the scalp of about 2 x 3 inches which indicated the wound of entry (Fig. 5) and scar marks in both feet indicating the exit wounds (Fig. 6). Patient underwent smallincision cataract surgery with posterior chamber intraocular lens implantation in the right eye and two months later in the left eye. The patient regained 6/6 BCVA in both eyes.

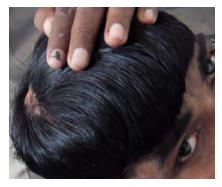

Fig. 5. Wound of entry. Alopecia with cataract.

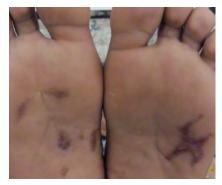

Fig. 6. Exit wounds.

Discussion

The progressively increasing dependence on electricity, unsafe wiring and hooking has resulted in a rise in injuries due to contact with electrical current.¹ The earliest record of cataract development from lightning shock was made by Saint Yves in 1722.² According to statistical data, 0.8-1% of all accidental deaths are caused by an electrical injury.³ Cataractogenesis following electrical trauma has been reported to occur with a latency period varying from immediately after injury to a few years after injury.⁴ The exact pathogenesis of the effect of electric current on the proteins

of the crystalline lens and the process of lenticular opacification is unclear.⁵ Hess⁶ and Croci⁷ proposed extensive epithelial damage as the cause of the lenticular opacities. Kiribuchi⁸ postulated that cataract was the result of uveitis and circulatory changes. Decreased permeability of the lens capsule, a direct coagulative effect on the proteins of the lens cells, powerful contraction of the ciliary muscle causing a concussion type of cataract due to mechanical damage, nutritional disturbances of the lens due to iritis and impaired circulation, or ultraviolet and infrared irradiation could be causative factors in electric cataract.

In our first case we found three circumscribed skip retinal lesions. These lesions are produced by electrical current when it passes through any structure of the body. There are some reports in various journals regarding the skip lesion:

• Gregory⁹ et al. showed that 'damage to the internal structures of the body may be spotty, with areas of normal-appearing tissue adjacent to burned tissue and with damage to structures at sites distant from the apparent contact points. Electrothermal heating is the main cause of muscle damage and is almost exclusively seen in high voltage accidents with prolonged (seconds) contact and current flow. The histologic change seen in muscle injury that results from direct contact with an electrical source is coagulation necrosis with shortening of the sarcomere. Muscle damage can be spotty, so areas of viable and nonviable muscle are often found in the same muscle group.'

• Marry¹⁰ et al. showed preretinal fibrosis and chorioretinal atrophy surrounding the optic nerve and two smaller regions superonasal and inferotemporal lesion of one of their patients. Results of optical coherence tomography (OCT) correlated with fundus examination findings, showing retinal thinning and retinal pigment epithelium/choriocapillary irregularity in the area adjacent to the optic nerve.

• Jin¹¹ et al. reported a case of retinal lesion due to electric injury which showed axial symmetrical meridional atrophies around the optic disk in both eyes in the patient's fundus fluorescein angiography and indocyanine green angiography image.

• Al Rabiah¹² et al. showed after histopathological examination that the retinal lesion contained relatively intact retinal neuropile although the retinal and choroidal circulations were severely compromised. Electroretinographic tests and pseudo-random binary stimulus visually evoked responses were useful in predicting the visual outcome.

In conclusion, high-voltage electrical injury usually causes unilateral cataract because current passes through a straight line connecting wound of contact and wound of exit and the affected eye but it can cause bilateral cataract earliest site is ipsilateral to the site of impact. Outcomes after surgery are very good if not associated with other ocular lesion like optic atrophy, retinal lesion, uveitis etc.

References

- 1. Dilraj Singh Grewal, Rajeev Jain, Gagandeep Singh Brar, Satinder Pal Singh Grewal. Unilateral electric cataract: Scheimpflug imaging and review of the literature. J Cataract Refract Surg 2007;33:1116-1119.
- 2. Saint Yves C. Les causes accidentelles qui peuvent blesser la vue. In: Nouveau Traité des Maladies des Yeux, les Remedes qui y Conviennent, & les Opérations de Chirurgie que Leurs Guérisons Exigent. Paris, France, Pierre-Augustin Le Mercier 1722;368-370. (Cited by Duke-Elder S. Textbook of Ophthalmology. St Louis, MO: Mosby 1954; vol. 6:6435-6442).
- 3. Bailey B, Forget S, Gaudreault P. Prevalence of potential risk factors in victims of electrocution. Forensic Sci Int 2001;123:58-62.
- 4. Hanna C, Fraunfelder FT. Electric cataracts. II. Ultrastructural lens changes. Arch Ophthalmol 1972;87:184-191.
- 5. Fraunfelder FT, Hanna C. Electrical cataracts. I. Sequential changes, unusual and prognostic findings. Arch Ophthalmol 1972;87:179-183.
- 6. Hess C. Experimentelles über Blitzcataract (Vorlaüfige Mitteilung). 7e Internationale Congress, Heidelberg, den 8-11 August 1888. Wiesbaden, Germany: JF Bergmann 1888;308-317.
- 7. Croci L. Cataratta elettrica sperimentale. Atti del Congresso della Societa Oftalmolologica Italiana, Parma 31st, 1932;3.
- 8. Kiribuchi K. Experimentelle Untersuchungen über Cataract und sonstige Augenaffektionen durch Blitzschlag. Albrecht von Graefes Arch Ophthalmol 1900;50:1-43.
- Zablocki G, Hagedorn C. Chorioretinal atrophy after electrical injury. Digital Journal of Ophthalmology 2011;17(3).
- 10. Cooper MA, Price TG. Electrical and Lightning injury. www.uic.edu/labs/lightninginjury/Electr&Ltn.pdf.
- 11. Jin CJ, et al. Electrical injury induced bilateral peripapillary meridional retina-choroidal atrophy: A case report. Retinal cases & brief reports 2011;5(3): 237-240.
- 12. Al Rabiah SMH, et al. Electric injury of eye. International Ophthalmology Volume 11, Number 1, 31-40





One Drop a day helps them see what matters most.¹⁻⁴



For over 10 years, Xalatan[®] and Xalacom[®] have offered patients effective glaucoma treatments with the convenience of one bottle, one drop, once a day.¹⁻⁴

References: 1. Xalatan® (latanoprost) Prescription Information, Pfizer Corporation HK Ltd, version date: Oct, 2012. 2. Xalacom® (latanoprost /kimolo) maleata) Prescription Information, Pfizer Corporation HK Ltd, version date: Jun 2009. 3. Parrish RK et al. Am J Opthalmol 2003;155(568-703. 4. Drug Office, Dept of Health, HKSAR – Search Drug Database http://www.drugoffice.gov.ht/eps/do/en/pharmaceutical_trade/search_drug_database.html

XALATAN* ABBREVIATED PACKAGE INSERT TRADE NAME: Xalatan* 0.005% w/v eve drops solution. PRESENTATION: Each bottle contains 2.5mL eve drops solution: 100 ml eve drops solution: cortains 0.005% platanoprost. INDICATIONS: Reduction of elevated intraocular pressure in patients with open angle glaucoma, chronic angle closure glaucoma and ocular hyperension. Reduction of elevated intraocular pressure and paediatic glaucoma. DisoSAGE In tail 11 drops into the affected evelot on catalins. Coll and evelot intraocular pressure and paediatic glaucoma, chronic angle closure glaucoma and ocular hyperension. Reduction of elevated intraocular pressure and paediatic glaucoma. Actor is and ocular hyperension. Reduction of elevated intraocular pressure and paediatic glaucoma. Actor is and ocular hyperensions. Reduction of elevated intraocular pressure and paediatic glaucoma. Actor is and ocular hyperensions. Reduction of elevated intraocular pressure and paediatic glaucoma. Actor is and coular hyperensions. Bay and clause "well hyperension. Bay and clause" well hyperension. Bay and clause "peeding and paediatic glaucoma. Actor is and coular hyperension. Bay and clause "hyperension and paediatic patients with a history of herepetic keratis, aphalic patients, in pseudophatic patients with no posterior less capatic and enterior charates of the contains and phate in the treated grain in the researce glause. Xalatan* evel does and and actor and there house have and and actor and press. Xalatan* evel does and and actor and there and and treates there and a streates of paradoxia label. Actor and there and press. Actor and press. Xalatan* evel does and and and paese. Treates. Xalatan* evel does and and and paese. Treates. Xalatan* evel does and and and paese. Treates. Xalatan* actor and there and and press. Treates and there and press. Xalatan* actor and there and there and press. Xalatan* actor and there and there and there and press. Xalatan* actor and there and there and press. Xalatan* actor and there and there and there and there

PREPARATION: Sep 2011 DOINTIFICE NUMBER: ALLIDIA NALCOM* ADDRESS NUMBERSET. TRADE NAME: Valuecem¹ we drops, solution 25mL, PRESENTATION: Each ml of Xalacom⁴ centains Somog latanoprost and 5mg timelol. INDICATIONS: Reduction of intrasocular pressure in patients with appen angle glaucoma and ocular hypertamisin who are insufficiently responsive to topic bat-babckers or prostaglandin sandopus. DDSAGE: Institl 1 drop into the «Rectad regist) does doily 27 and 37 degree atriosectional: block, over 1 cartiace failure, cardiogene stock: WARNINDS & PRECATIONE: History of models and cardiar exections, including death due to Discribus attribus and cardiar degrees to this according were town be nerror exection failed malarities. The source charding bottomic hypertageness 27 and 37 degree atriosectional: block, over 1 cardiagene stock: WARNINDS & PRECATIONE: History of models atterns, areas cardia degree attributer to according atterns, areas cardiade to activate atterns with a source town with a source stock were been regreated following administration of models hashes to hyperthypertageness. Provide head to activate atterns hypertypertageness were a sphale: to paratice town and area applicate to paratice atterns that and the source of the stock and were an Prinzmetal angins, severe peripheral and central cristed and the source of the stock and the source of the stock and the stock and the source of the stock and the stock and the source of the stock and the sourc

FULL PRESCRIBING INFORMATION IS AVAILABLE UPON REQUEST.



Pfizer Corporation Hong Kong Limited 18/F., Kerry Centre, 683 King's Road, Quarry Bay, Hong Kong Tele (582) 2811 9711 – Fax: (852) 2579 0599 Website: www.pfizer.com.hk

Asian Journal of OPHTHALMOLOGY

Volume 13 • Issue 4 • 2014 • 1560-2133

www.asjoo.com www.kuglerpublications.com

KUGLER PUBLICATIONS